Journal of Clinical and Medical Images

Clinical Image ISSN: 2640-9615 | Volume 5

Delayed Asymptomatic ICI-Related Colitis in Renal Cancer

Zampiva I, Merler S, Zacchi F*, Rossi A and Zivi A

Department of Medicine, via due muri 1 a Concesio (BS), Italia

*Corresponding author:

Francesca Zacchi,

department of medicine, via due muri 1 a Concesio (BS), Italia, Tel: 3206062346; E-mail: francyzacchi@gmail.com Received: 10 May 2021 Accepted: 10 June 2021 Published: 15 June 2021

Copyright:

©2021 Zacchi F et al., This is an open access article distributed under the terms of the Creative Commons Attribution License, which permits unrestricted use, distribution, and build upon your work non-commercially.

Citation:

Zacchi F et.al. Delayed Asymptomatic ICI-Related Colitis in Renal Cancer. J Clin Med Img. 2021; V5(10): 1-2

Clinical Image

A 47-year-old male patient with metastatic clear cell renal cells carcinoma with sarcomatoid features underwent a restaging CT scan while on second-line systemic treatment with Sunitinib. The disease had already spread to lungs, bones, muscles and right adrenal gland.

The patient received first-line treatment with Immune-Check-point-Inhibitors (ICI), Nivolumab and Ipilimumab, which were discontinued around 8 months earlier because the development of severe (Grade 3 according to CTCAE v5.0) immune mediated hepatitis. This occurrence was treated and resolved with high dose steroids. The CT scan showed a progressive disease on the right adrenal gland and a pathological thickening of the ascending colon

(Figure A). A pancolonoscopy was performed (Figure B) and the biopsy showed severe chronic active inflammation in keeping with inflammatory bowel disease (IBD)-like colitis [1]. The patient was completely asymptomatic; he did not report any past medical history of IBD or recent bowel issues. Stool sample with cultures ruled out an infectious issue.

According to the aforementioned findings, a diagnosis of immune-checkpoint inhibitors related- colitis was therefore made. Sunitinib was discontinued and the patient was started on high dose steroids with a 6-weeks titration period [2, 3]. After 8 weeks, the repeated pancolonoscopy and biopsy described a dramatic improvement of the overall picture.

A further line of treatment for kidney cancer was considered.

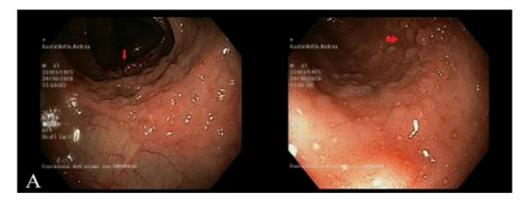

Figure A: Pathological thickening of the ascending colon

clinandmedimages.com 1

Volume 5 Issue 10 - 2021 Clinical Image

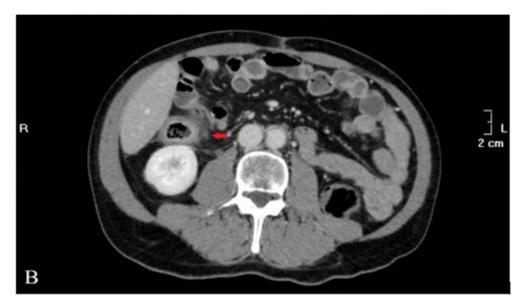

Figure B: chronic active inflammation

Symptomatic colitis is one of the most common side effects associated to ICI therapies. It usually occurs after 6 weeks of treatment. Late (i.e. within 3 months) post-discontinuation ICI-related colitis is not usual and very late post-discontinuation ICI-related colitis are extremely rare [4].

Nevertheless, this diagnosis should be taken into consideration in the differential diagnosis of unexplained and/or asymptomatic colitis in patients who were exposed to immunotherapies.

References

- Wang Y, Abu-Sbeih H, Mao E, Ali N, Qiao W, Trinh VA, et al. Endoscopic and Histologic Features of Immune Checkpoint Inhibitor-Related Colitis. Inflamm Bowel Dis. 2018; 24: 1695-1705.
- Bhavana Pendurthi Singh, John L Marshall, Aiwu Ruth He. Workup and Management of Immune-Mediated Colitis in Patients Treated with Immune Checkpoint Inhibitors. the Oncologist. 2020; 25: 197-202.
- Weber JS, Katharina C Kähler, Axel Hauschild. Management of immune-related adverse events and kinetics of response with ipilimumab. J Clin Oncol. 2012; 30: 2691-7.
- Marcus A. Couey, R Bryan Bell, Ashish A Patel, Meghan C Romba, Marka R Crittenden, Brendan D Curti, et al. Delayed immune-related events (DIRE) after discontinuation of immunotherapy: diagnostic hazard of autoimmunity at a distance. Journal for ImmunoTherapy of Cancer. 2019; 7: 165.

clinandmedimages.com 2