Journal of Clinical and Medical Images

Clinical Image ISSN: 2640-9615 | Volume 5

Metastases of the Cranial Vault with Giant Subcutaneous Masses of Breast Cancer

Published: 24 May 2021

Mbarki I*, Touimi SH, Elkacemi H, Kebdani T, Elmajjaoui S, Benjaafar N

Department of Radiotherapy, National Institute of Oncology, Rabat, Morocco

*Corresponding author:

Imane Mbarki,

Department of Radiation Oncology, National Institute of Oncology, Mohammed V University, Rabat, Morocco,

E-mail: imanemb25@gmail.com

Keywords:

Metastases, Cranial vault; Giant subcutaneous masses.

Received: 28 Apr 2021 **Copyright:**Accepted: 18 May 2021 ©2021 Mbarl

©2021 Mbarki I et al., This is an open access article distributed under the terms of the Creative Commons

Attribution License, which permits unrestricted use, distribution, and build upon your work non-commercially.

Citation:

Mbarki I et.al. Metastases of the Cranial Vault with Giant Subcutaneous Masses of Breast Cancer. J Clin Med Img 2021; V5(9): 1-2.

Clinical Image

Bone is the second most common site metastasis in breast cancer after lungs, usually occurs in the advanced stages of the disease. Breast cancer metastases to the neurocranium may involve the bone, the dura, or the brain parenchyma. However, metastatic of cranial vault concomitant with subcutaneous mass lesions are exceptionally rare with only small numbers of reported literature. Magnetic resonance imaging is the diagnostic method of choice. The therapeutic option of choice is surgical resection if it's feasible. Radiation therapy palliative is indicated for patients with painful skull metastases or surgical recused.

We reporting a case of 56-year-old women who was operated on 2 years ago for right breast cancer and lost to follow-up. The patient presented 3 years later for diffuse pain. Clinical examination (Figure1) found a hard cranial swelling painful on palpation. A chest-abdominal-pelvic CT scan showed lytic lesions in the sternum, clavicle, and vertebrae of metastatic allure. The brain MRI showed multiple lesions of the cranial vault, the largest is left fronto-parietal with meningeal extension infiltrating the upper longitudinal sinus that remains permeable and skin extension measuring 90x60x55 mm, of secondary appearance (Figure 2,3). The patient received palliative chemotherapy with epiribucin-paclitaxel, with analgesic radiotherapy on the skull at a dose of 30 Gy in 3 Gy/ fraction.

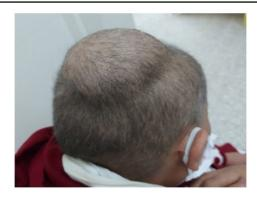

Figure1: Clinical examination showing the cranial swelling

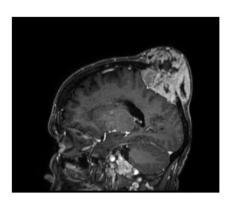

Figure 2: Sagittal slice MRI image objective cranial vault lesion with subcutaneous mass.

clinandmedimages.com 1

Volume 5 Issue 9 -2021 Clinical Image

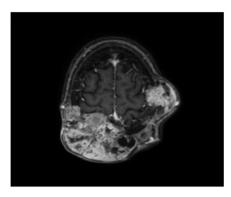

Figure 3: T1 axial slice MRI image showing multiple bone lesions with meningeal extension

clinandmedimages.com 2