# Journal of Clinical and Medical Images

# **Clinical Image**

#### ISSN: 2640-9615 | Volume 5

# Sciatic Palsy with Thigh Hydatidosis

# Iken M<sup>1</sup>, Boussaidane M<sup>2</sup>, Lmimouni B<sup>1</sup> and Boussouga M<sup>2\*</sup>

1 Parasitology and Mycology laboratory, Mohamed V military teaching Hospital, Morocco 2 Department of Trauma and Orthopedic surgery, Mohamed V military teaching Hospital, Morocco

#### \*Corresponding author:

Mostapha Boussouga, Department of Trauma and Orthopedic surgery, Mohamed V military teaching Hospital, Morocco, Tel: (212) 661206525, E-Mail: bousiken@yahoo.fr

#### **Keywords:**

Hydatid; Cyst; Thigh

# **Clinical Image:**

A patient of 62-year-old was referred to our center because of a painful posterior left thigh swelling associated with paresthesias of common fibular and tibial nerves areas.

MRI had permitted to identify three contiguous cystic formations extended over the lower 2/3 of the thigh, with multi vesicular content and regular walls, they push back and separate the hamstring muscles and produce a trilobed mass extended over a height of 21 cm (Figure 1).

Our Patient underwent total surgical removal of all cystic formations, combined with a washing with the use of hypertonic saline solution; the sciatic nerve was in direct contact with the cystic formations which compress it and appearing flattened.

Diagnosis was made postoperatively on cytological study with presence of particulate material containing scolices with dispersed retractile hooklets (PAS and acid fast positive), and bits of the laminated membrane with parallel striations (Figures 2).

Received: 28 Feb 2021 Accepted: 19 Mar 2021 Published: 24 Mar 2021

# **Copyright:**

©2021 Boussouga M et al., This is an open access article distributed under the terms of the Creative Commons Attribution License, which permits unrestricted use, distribution, and build upon your work non-commercially.

### **Citation:**

Boussouga M et.al. Sciatic Palsy with Thigh Hydatidosis. J Clin Med Img 2021; V5(6): 1-1.

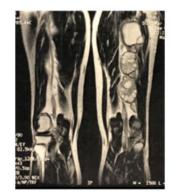

**Figure 1:** Biological diagnosis of hydatid involvement was strongly suspected on the base of serological examinations (Western Bloot and ELI-SA).

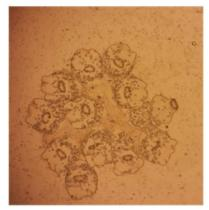

**Figure 2:** Medical treatment using Albendazol was performed for 03 postoperative months. No pain and no recurrence were observed after 03 years of clinical and radiological monitoring, functional recovery was completely achieved.