Journal of Clinical and Medical Images

Clinical Image

ISSN: 2640-9615

Malignant Lymphoma of the Ileum Diagnosed with Trans-Fistula Biopsy

Kosuke Iwano, Akira Kurita*, and Shujiro Yazumi

Department of Gastroenterology and Hepatology, Kitano Hospital, Tazuke Kofukai Medical Research Institute, Japan

Volume 3 Issue 5- 2020 Received Date: 16 Feb 2020 Accepted Date: 05 Mar 2020 Published Date: 12 Mar 2020

2. Keywords

Malignant lymphoma in the gastrointestinal tract; Trans-fistula biopsy; Tumor-bowel fistula

3. List of Abbreviation:

Malignant Lymphoma (ML)

1. Clinical Image

A 55-year-old man was admitted to our hospital with watery diarrhea for two months. Physical examination was unremarkable. Biochemical parameters were normal. CA19-9 and CEA were within normal range, and soluble interleukin-2 receptor was slightly elevated. Contrast-enhanced computed tomography revealed the ileac tumor with cavity adjacent to the rectum [Figure 1]. Barium enema demonstrated rapid flow of contrast into the terminal ileum from the recto-ileac fistula. Colonoscopy showed a large ulceration with a fistula in the lower rectum. The colonoscope could reach the ileum through the fistula [Figure 2] and biopsy was performed from the fistula. The histopathological examination revealed non-Hodgkin's large diffuse B-cell lymphoma [Figure 3]. Although malignant lymphoma (ML) in the gastrointestinal tract has been reported to cause intestinal fistula, ML causing tumor-bowel fistula without chemotherapy was rarely reported. The development of capsule endoscopy and double-balloon enteroscopy has improved the evaluation of small-bowel tumors, but preoperative diagnosis of small-bowel tumors is still challenging. When the patients who were suspected of small-bowel tumor presented the fistula between small-bowel and colon, physicians should attempt to perform a biopsy not only from the ulcerous mucosa but also from the fistula.

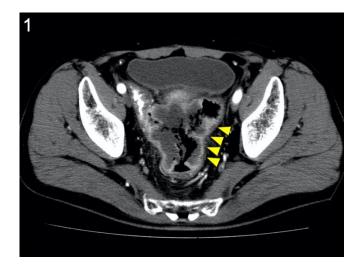

Figure 1: Contrast-enhanced computed tomography revealed the ileac tumor with cavity adjacent to the rectum

Volume 3 Issue 5 -2020 Clinical Image

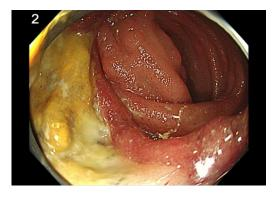

Figure 2: Endoscopic view of the ileum through the fistula.

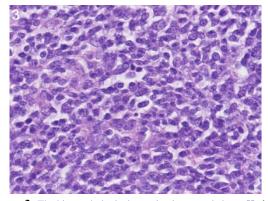

 $\label{Figure 3: The histopathological examination revealed non-Hodgkin's large diffuse B-cell lymphoma.}$